



INTERNATIONAL JOURNAL OF NEGATIVE RESULTS

ISSN NO: 2641-9181

Case Report

DOI : 10.14302/issn.2641-9181.ijnr-17-1859

Pericentric Inversion in Chromosome 10 in a Girl, Inherited From a Phenotypically Normal Mother: Case Report and Literature Review

Maryam Sotoudeh Anvari¹, Behrang Taghvaei², Mohammad Vasei^{3,*}

¹Department of Pathology, Tehran Heart Center, Tehran University of Medical Sciences ,Tehran, Iran ²Department of pediatrics, Amir-al- Momenin Hospital, Semnan University of Medical Sciences, Semnan, Iran ³Department of Pathology and Cell therapy based research center, Digestive Disease Research Institute, Shariati Hospital, Tehran University of Medical Sciences, Tehran, Iran

Abstract

Pericentric inversions in chromosome 10 are regarded as both common and rare conditions, based on breakage and rearrangement within each specific segment.

We present phenotypic and cytogenetic characterizations of a rare recombinant chromosome 10, namely inv (10)(p11q26), in a 13-month-old flabby girl associated with a maternal pericentric inversion.

A review of the literature on the different aspects of this condition is also provided.

Corresponding author: Mohammad Vasei, Department of Pathology and Cell therapy based research center, Digestive Disease Research Institute, Shariati Hospital, Tehran University of Medical Sciences, Tehran, Iran

Keywords: Pericentric Inversion, Chromosome 10, Abnormal phenotype

 Received : Nov 03, 2017
 Accepeted : Dec 14, 2017
 Published : Dec 25, 2017

Editor: Huseyin Bekir, Professor Doctor in Department of Materials Science and Nanotechnology Engineering, KTO Karatay University, Konya, Turkey, Email: <u>vildizhb@gmail.com</u>



Introduction

Inversions as a subclass of chromosome mutations constitute structural chromosome anomalies with arrangements in normal genetic material. A minimum of 2 breaks in 1 chromosome is required for the occurrence of inversion, ^{1, 3} in which the intercalated fragment rotates 180° and reinserts into the chromosome and the breaks reintegrate. If the inverted segment includes the centromere (with the involvement of both arms), the inversion is classified as *peri*centric and if the 2 breaks appear on the same side of the centromere (in the same arm), the inversion is categorized as *para*centric. ²

Most inversions are usually balanced rearrangements and do not cause an abnormal phenotype in carriers. However, if the breakage occurs within a functional gene, there is an increased risk of meiotic errors, which can lead to infertility or early spontaneous fetal loss. ¹ On the basis of a study on 33 families, Collinson et al ⁴ revealed that a small pericentric inversion in chromosome 10, namely inv(10) (p11.2q21.2), is a common chromosomal variant rather than an aberration.

Drawing upon comparative genomic hybridization array, Ciuladaite et al ⁵ reported a large pericentric inversion in chromosome 10, namely inv(10)(p15.1q26.12), in 2 relatives in 1 family with idiopathic intellectual disability as a rare chromosomal abnormality.

The present report describes a patient with a pericentric inversion in chromosome 10 with hypotonia and convulsion, in association with a maternal pericentric inversion.

We employed various online data bases specifically Google Scholar, Scopus, and PubMed—on English articles in September 2017. We tested various keywords such as "pericentric inversion in chromosome 10", "chromosome 10 inversion", and "inv(10)(p xx q xx)" in nontumoral subjects in these databases.

Case report :

A 13-month-old girl was referred to our center for chromosome evaluation via the observation of facial dysmorphism, hypotonia, convulsion, and developmental delay by a neurologist.



The only child of healthy-looking unrelated parents, the patient was a full-term baby with 3500 g birth weight. She had a prenatal history of oligohydramnios, with no evidence of abortion in the mother. Moreover, she had major clinical malformations—comprising dolichocephaly, hypertelorism, micrognathia, low-set ears, frontal bossing, moderate mental retardation, convulsion, bilateral hip dislocation, pectus excavatum, muscular hypotonia, walking difficulty, and umbilical hernia. Laboratory tests were within normal limits. Family history and karyotype analysis demonstrated that a phenotypically normal maternal uncle was a carrier for this chromosomal anomaly. Additionally, she had twin

maternal aunts with a phenotype similar to hers who had died at 6 months and 19 years old, respectively, without genetic study.

After blood sampling, lymphocyte culture on Na-heparin peripheral blood was performed using conventional methods in an RPMI (Roswell Park Memorial Institute) 1640 medium supplemented with phytohemagglutinin and fetal bovine serum at 37°C for 72 hours. Thereafter, the cells were harvested by adding

colcemid before they were treated with a hypotonic solution (0.075 M KCl) and fixed us-ing 3:1 methanol/ glacial acetic acid. The metaphases were stained with a trypsin–Giemsa procedure (Giemsa-banding). The constitutive heterochromatin at the centromeres was evaluated via C-banding stain, with the chromosomes exposed to a saturated alkaline solution of barium hydroxide, before Giemsa staining.

Twenty metaphases were analyzed using Cyto Vision software. Chromosome analysis revealed that all the cells had a pericentric inversion in 46,XX,inv(10) (p11q26) in Giemsa-banding. This finding was rechecked in C-banding, which resulted in the extension from the pericentromeric region to almost the near telomere in the short arm of chromosome 10 (Fig. 2 and 3).

Cytogenetic study was also performed in the patient's parents. The mother was a carrier with an identical pattern, whereas the father had a normal





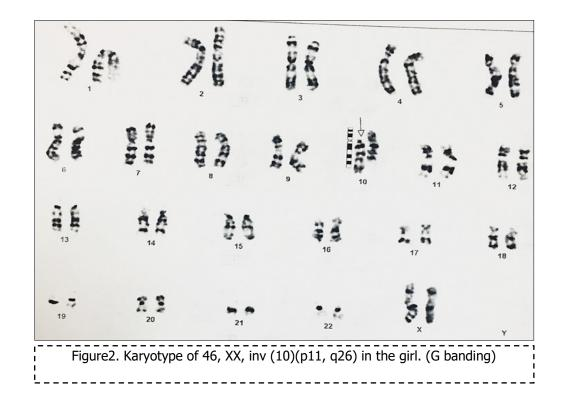

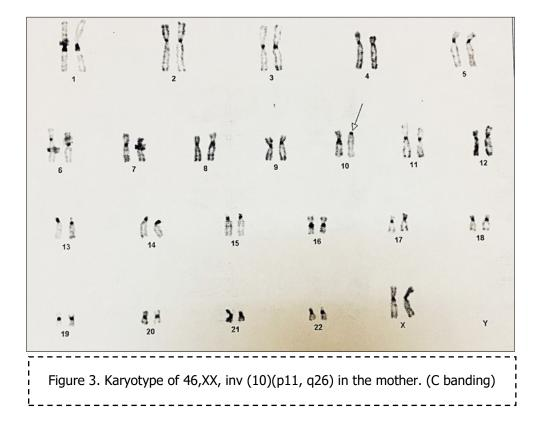



Freely Available Online



la	ble 1. Details of 59 cases of pericentric inversions in c		
Researcher(s)	Karyotype theme	Clinical Impression	Ref. Numbe
Bedeschi et al. (2006)	duplication of chromosome 10p was present in one case, inherited from a pericentric chromosome 10 inversion	Agenesis of the corpus callosum	[11]
Chen et al (2016)	rec(10) dup(10p)inv(10)(p11.2q26.3) in a fetus associated with paternal pericentric inversion	A 35-year-old woman underwent amniocentesis at 18 weeks of gestation because of an advanced maternal age	[12]
Gilling et la. (2006)	pericentric inv(10)(p11.2q21.2) in 20 unrelated families	phenotypically silent	[9]
Ciuladaite et al . (2014)	Relatives with opposite chromosome constitutions, rec (10) dup (10p) inv (10) (p15.1q26. 12) and rec (10) dup (10q) inv (10) (p15. 1q26. 12), due to a familial	idiopathic intellectual disability	[5]
Ravel et al. (2006)	46, XY, inv(10) (p12q23) 46, XY, inv (10(p15.3q21.1) 46,XY,inv(10) (p12q21.1) survey of over 10 000 sperm donor karyotypes	Not Applicable(N/A)	[13]
Collinson et al. (1997)	Pericentric inv (10) (p11.2q21.2) In 33 families	A normal phenotype in 21/33 families.	[4]
de la Chapelle et al. (1974)	-46, XY inv(10) (p1q21) -46, XX inv(10)(pllqll)	-Childless at age 34. Hypogonadotrophic hypogonadism. Delayed neuromuscular development Hypertelorism, broad forehead. Agenesis of the corpus callosum. Ambiguous genitalia.	[14]
Axelsson et al. (1984)	an inversion on chromosome 10	1/134 patients with paranoid psychosis	[15]
Cozaru et al. (2012)	1 case with inversion on chromosome 10	1/229 couples with reproductive disorders	[16]
Helszer et al. (2003)	46, XY, inv (10) (p15.2q11.22). ish inv(10) (p15.2q21.3)(p15×3)(q21×3)(p15conq21×2)	In a patient with hypogonadotropic hypogonadism	[10]
Morin et al. 2017)	inv(10)(p11.2q21.2)	reproductive pathology	[17]
Thomas et al. (2008)	inv(10) (p11.2q21.2)	N/A	[18]
Deloukas et al. (1973)	Pericentric inversion, inv (10), in a mother and aneusomy by recombination, inv (10), rec (10) (p15, q24), in her son		[19]





Kosztolányi et al. (1995)	a pericentric inversion of chromosome 10	Craniofacial anomalies, arachnodactyly, and severe developmental failure protruding eyes, feeding difficulties, and mental retardation.	[20]
Lorda-Sanchez et al. (1999)	pericentric inversion of chromosome 10 46, XX (p13;q22) pat	Encephalomyopathy with MELAS and Kearn-Sayre syndrome features.	[21]
Lin et al. (1998)	pericentric inversion of chromosome 10, inv (10) (p11.2q21.2)	In 2/8, affected persons with familial eosinophilia	[22]
Teyssier et al. (1983)	Inv (10) (p15q11) and inv (10)(p11q21)	in two infertile men	[23]
Lansky et al. (1981)	Infant: 46, XY, rec (10), dup p, inv (10) (p11q26) mat. The mother: (46, XX, inv (10) (p11q26).	Ambigous genitalia and Trisomy 10p phenotype (Dolichocephaly, Frontal bossing Long narrow face, Protruding occiput, Hairlip, Cleft palate Palpebral fissures, long and horizontal, Arched eyebrows Hypertelorism, Broad nasal bridge Turtle's beak, Large, low set, posteriorly rotated ears, Narrow thorax and pelvis, Mottled skin Scoliosis, Limbs Hyperflexed upper limbs, Camptodactyly Clinodactyly, Lower limbs abducted, flexed, Clubfoot, Hypotonia, Hypoplastic male genitalia)	[24]
Yunis et al. (1981)	46, XY, der (10) (10pter \rightarrow 10q25: 10p12 \rightarrow 10pter) mat.	Developmental delay, malrotated right kidney, Bifid spina, face dysmorphism	[25]

karyotype. Chromosome analysis also showed a large pericentric inversion in chromosome 10, involving the region between bands p15 and q26, in 1 maternal uncle. The phenotype of the mother and uncle was normal. Figure 1 is a simplified pedigree of the patient's maternal family. [spina, face dysmorphism] of 1.98%, especially in African Americans. ⁸ Demirhan et al ⁷ suggested that the 10p-q critical regions are involved in the pathogenesis of aggressive behaviors and hyperactivity as genetic neurodevelopmental disorders.

Table 1 lists a number of related studies in diverse areas for our topic.

DISCUSSION

The most common pericentric inversion reported in humans is in chromosome 9, with an incidence Inversions are found across the spectrum of anifestations, from phenotypically silent to neurologic





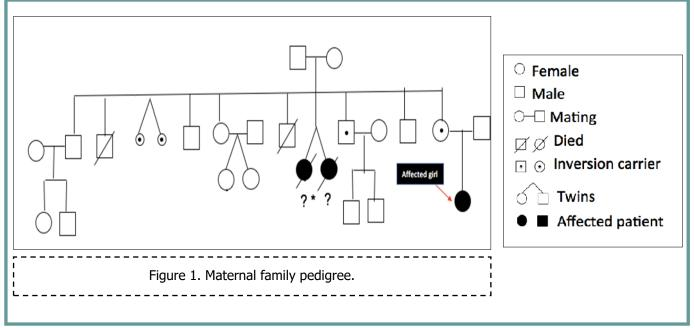

and reproductive consequences. With respect to the absence and presence of phenotypical changes, Gilling et al ⁹ were first to reveal that pericentric inv(10) (p11.2q21.2) is common in cytogenetic laboratories without association with phenotypical abnormalities among northern Europeans. Subsequently, Helszer et al ¹⁰ reported a case of idiopathic hypogonadotropic hypogonadism with 46,XY,inv(10)(p15.2q11.22).ish inv (10) and muscular weakness in the left lower limb.

We found only 1 article with a similar breakpoint (p11q26) in a child who had an additional trisomy 10p phenotype due to the duplication of chromosome 10 p arm with a phenotypically normal mother. 24 Trisomy 10p phenotype was pointed out by Lansky et al 24 and Bedeschi et al. 11

Given that our symptomatic patient had asymptomatic mother and uncle in the presence of identical cytogenetic abnormalities, it seems that her phenotypic changes cannot be completely explained with her karyotype findings.

Array-based comparative genomic hybridization is able to explore loss or gain of chromosome material much more precisely than conventional chromosome analyses; it can, therefore, help us explain dimorphism and specific rearrangements in patients.

The salient limitation of the present case report is that we had no access to the results of the patient's blood analysis.

Conclusion

In summary, we described a flabby girl with developmental delay and convulsion and cytogenetic characterization of inv(10)(p11q26) associated with a pericentric inversion in first and second-degree relatives.

Acknowledgement

We thank Mrs Samira Ahamadpour and Mrs Hedyeh Vasei for their assistance in our cytogenetic study.

Reference

- McPherson RA, and Pincus MR. Henry's Clinical Diagnosis and Management by Laboratory Methods, 23rd ed. St.Louis, Missouri:Elsevier; 2017,69:1337-59.
- Gardner RJM, Sutherland GR, Shaffer LG, editors. Chromosome abnormalities and genetic counseling. 4th ed. New York: Oxford University Press; 2012.p. 161-77.
- Collins RL, Brand H, Redin CE, Hanscom C, Antolik C, Stone MR, et al. genome. Genome Biol 2017 Mar 6;18(1):36.
- Collinson MN, Fisher AM, Walker J, Currie J, Williams
 L, Roberts P. Inv(10) (p11.2q21.2), a variant chromosome. Hum Genet. 1997 Dec;101(2):175-80.
- 5. Ciuladaite Z, Preiksaitiene E, Utkus A, Kučinskas V.





Relatives with opposite chromosome constitutions, rec(10) dup(10p)inv(10)(p15.1q26.12) and rec(10) dup(10q)inv(10)(p15.1q26.12), due to a familial pericentric inversion. Cytogenet Genome Res. 2014;144(2):109-13

- 6. Grouchy DJ, Turleau C. Clinical atlas of human chromosomes. New York: Wiley, 1977:100-5.
- Demirhan O, Pazarbaşi A, Tunç E, Karahan D, Tanriverdi N, Avci A, Tahiroğlu AY. The effect of a de novo pericentric inversion (10) (p11.1;q22.1) on aggressive behavior and hyperactivity. Genet Couns 2009;20(1):69-71
- Abdous A, Pen-Ming L. Ming, Hosam T, Salem E, Reece A. The clinical importance of pericentric inversion of chromosome 9 in prenatal diagnosis. J Mat Fetal Investigation1997; 7:126-8.
- Gilling M, Dullinger JS, Gesk S, Metzke-Heidemann S, Siebert R, Meyer T, Brondum-Nielsen K, Tommerup N, Ropers HH, Tumer Z, Kalscheuer VM, Thomas NS. Breakpoint cloning and haplotype analysis indicate a single origin of the common Inv (10)(p11.2q21.2) mutation among northern Europeans. Am J Hum Genet. 2006 May;78(5): 878-83.
- Helszer Z, Lach J, Nowacka J, Constantinou M, Kaluzewski B: Inv(10) in a patient with hypogonadotropic hypogonadism. J Appl Genet 2003; 44:225-29.
- Bedeschi, M. C Bonaglia, R. Grasso, A. Pellegri, Agenesis of the corpus callosum: clinical and genetic study in 63 young patients. Pediatric Neurology 2006;34 186-93.
- Chen CP, Ko TM, Su YN, Wang LK, Chern SR, Wu PS, et al. Prenatal diagnosis and molecular cytogenetic characterization of rec(10) dup(10p)inv(10) (p11.2q26.3) in a fetus associated with paternal pericentric inversion, Taiwanese Journal of Obstetrics and Gynecology ; 2016 55:733-37.
- 13. Ravel C, Berthaut I, BressonJL , Siffroi JP , Prevalence of chromosomal abnormalities in phenotypically normal and fertile adult males: largescale survey of over 10 000 sperm donor karyotypes. Human Reproduction 2006; 21:1484-89.

- J, Herva R, Saarni M, et al. Pericentric inversions of human chromosomes 9 and 10. Am J Hum Genet. 1974 Nov; 26:746-66.
- Axelsson R, Wahlstrom J, Chromosome aberrations in patients with paranoid psychosis . Hereditas 1984; 100 :29-31.
- Cozaru GC, Butnariu LI, Gorduza EV. Genetic counselling in reproductive disorders. Procedia -Social and Behavioral Sciences 2012; 33:213-17.
- Morin SJ, Eccles J, Iturriaga A,Zimmerman RS, Translocations, inversions and other chromosome rearrangements. Fertility and Sterility 2017; 107: 19-26.
- Thomas NS,Bryant V,Maloney V, Cockwell AE. Investigation of the origins of human autosomal inversions, Human genetics 2008; 123 : 607-616.
- Deloukas P, French L, Meitinger T, Moschonas NK. Report of the third international workshop on human chromosome 10 mapping and sequencing 1999, Cytogenetic and Genome Research 2000;90: 1-12.
- Kosztolányi G, Weisenbach J, Méhes K. Syndrome of arachnodactyly, disturbance of cranial ossification, protruding eyes, feeding difficulties, and mental retardation. American Journal of Medical Genetics 1995; 58:213-16
- Lorda-Sanchez I, Garcia-Ruiz PJ, Rodriguez de Alba M, Montoya J, Playan A, Sarasa JL, Trujillo MJ, Sanz R, Ramos C, Ayuso C. A MELAS phenotype and a paternal inherited inversion of chromosome 10 in a female patient.Genet Couns 2000;11(3):261-5.
- Lin AY, Nutman TB, Kaslow D, Mulvihill JJ .Familial eosinophilia: Clinical and laboratory results on a US Kindred, American Journal of Medical Genetics1998; 76: 229-37.
- Teyssier M, Moreau N. Familial pericentric inversion of chromosome 10. 2 new cases. Ann Genet. 1983;26(3):183-6. French.
- Lansky-Shafer SC, Daniel WL, Ruiz L. Trisomy 10p produced by recombination involving maternal inversion inv(10)(pllq26). J Med Genet 1981 Feb;18 (1):59-61.
- 25. Yunis E, de Caballero OT .Duplication deficiency as a result of meiotic segregation of a maternal inv(10).
- 14. de la Chapelle A, Schröder J, Stenstrand K, Fellman